

International Journal of Clinical & Medical Imaging



ISSN : IJCMI Volume 1 • Issue 5 • 1000206 May, 2014 http://dx.doi.org/10.4172/ijcmi.1000206

Clinical Image

Title: Central Serous Chorioretinopathy

Melania Cigales^{1*}, Jairo Hoyos-Chacon¹ and Jairo E. Hoyos¹ *Instituto Oftalmologico Hoyos, Barcelona, Spain*

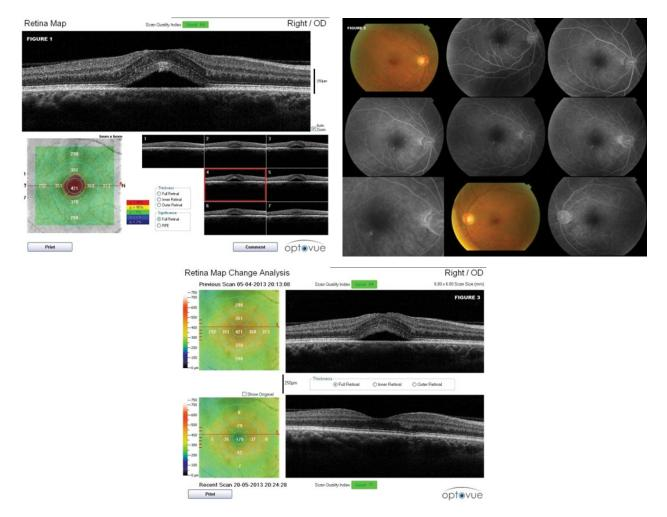

Male, 49 years old, with blurred and distorted vision in the right eye for 3-4 months. No known systemic disease, no history of taking medication in the previous months. Uncorrected visual acuity (UCVA) was 20/25 and not improved with optical correction. In the Amsler grid test the patient complained of wavy central lines. The ophthalmological examination showed central serous chorioretinopathy. The optical coherence tomography (OCT) showed an accumulation of subretinal fluid, separating the neurosensory retina from the pigment epithelium (Figure 1). Fluorescein angiography confirmed the diagnosis and showed a small hyperfluorescent leakage point away from the macula (Figure 2), so we decided to perform laser photocoagulation at this point. UCVA one month later was 20/15 and the OCT showed subretinal fluid reabsorption. Figure 3 compares OCT prior to treatment and the outcome 1 month post treatment.

*Corresponding author: Melania Cigales, Instituto Oftalmologico Hoyos, Barcelona, Spain, E-Mail: mcigalesj@gmail.com **Copyright:** © 2014 Cigales M. This is an open-access article distributed under the terms of the Creative Commons Attribution License, which permits unrestricted use, distribution, and reproduction in any medium, provided the original author and source are credited.