

# International Journal of Clinical & Medical Imaging

#### Case Blog

## Intra-hepatic Atherosclerosis Disease: An Incidental Finding in Acute Abdominal Pain Patient

Patrick Francois Tarquino<sup>1</sup>, John Elkin Pedraza<sup>2</sup> and Juan S Barajas-Gamboa<sup>3\*</sup>

<sup>1</sup>Universidad del Rosario, Departamento de Radiología, Bogotá DC, Colombia

<sup>2</sup>Universidad Pontificia Javeriana, Departamento de Medicina, Bogotá DC, Colombia

<sup>3</sup>Universidad Autónoma de Bucaramanga, Departamento de Cirugía, Bucaramanga, Colombia

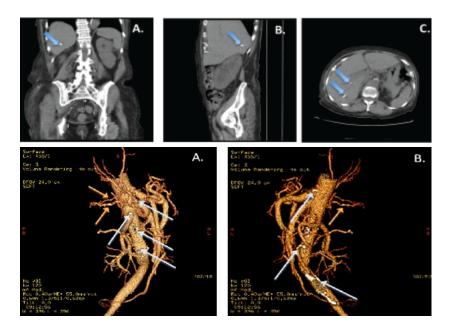

Figure 1: A) Axial B) Coronal C) Parasagittal views from Abdominal CT Scan demostrates arterioesclerotic plaques on proper hepatic arteries ("Blue Arrows").

Figure 2: 3D Reconstruction of Abdominal Computed Tomography Angiography demostrates arterioesclerotic plaques on hepatic proper arteries "Orange Arrows". Images show as well arterioesclerotic plaques on descending aorta "Blue Arrows".

#### Introduction

A 69 year-old female was incidentally diagnosed to have an intra-hepatic atherosclerosis disease on 3D Reconstruction of Abdominal Computed Tomography Angiography performed at the Emergency Room, while surgeons and urologist were evaluating an acute abdominal pain in a patient with several comorbidities. The radiological findings and differential diagnosed are briefly discussed. For academic, research and publication purposes, the patient signed an informed consent.

Keywords: Abdominal pain; Atherosclerosis disease; Intrahepatic; Vascular biology.

### **Clinical Scenario/Question**

A previously well-known 69 year-old female with a large medical history of Systemic Lupus Erythematous (SLE), Lupus Nephritis (LN), Hypertension (High Blood Pressure), Hypothyroidism, Antiphospholipid Syndrome (APS) Chronic renal disease stage III B, episode of extensive Deep Vein Thrombosis (DVT) in the right lower limb and

<sup>\*</sup>Corresponding author: Juan S Barajas-Gamboa, Universidad Autónoma de Bucaramanga, Departamento de Cirugía, Bucaramanga, Colombia, Tel: 1 858-246-1004; E-mail: jbarajasgamboa@gmail.com

*Citation:* Tarquino PF, Pedraza JE, Barajas-Gamboa JS (2016) Intra-hepatic Atherosclerosis Disease: An Incidental Finding in Acute Abdominal Pain Patient. Int J Clin Med Imaging 3: 525. doi:10.4172/2376-0249.1000525

**Copyright:** © 2016 Tarquino PF et al. This is an open-access article distributed under the terms of the Creative Commons Attribution License, which permits unrestricted use, distribution, and reproduction in any medium, provided the original author and source are credited.

Pulmonary Embolism (PE), an episode of Multiple Organ Failure (MOF), that required Renal Replacement Therapy (RRT), was brought to the emergency room consulting for a suddenly acute abdominal pain focused in the right lumbar region and right flank, intensity 8/10 in the Visual Analog Scale (VAS), associated with nauseas, vomiting.

Abdominal CT scan and CT urography were performed by general surgeon recommendation. Abdominal CT scan images showed a hypodense, homogeneous, well- demarcated lesion of  $42 \times 38$  mm, without the presence of enhancement, nearly the bifurcation of the right common iliac artery, which implies adnexal origin. No free abdominal fluid was observed and no intra-abdominal collections were considered (Figure 1).

CT urography reported right hydroureteronephrosis, hepatic residual calcifications and pelvic cystic lesion with no relevant anatomical impact in this area. Secondary to the wide range of findings and unclear principal diagnosis, a 3D Reconstruction of Abdominal Computed Tomography Angiography was ordered, incidentally diagnosed to have an intra-hepatic atherosclerosis (Figure 2).

What is the possible diagnosis?

- 1. Intra-hhepatic atherosclerosis
- 2. Hematogenous metastasis
- 3. Giant cell arteritis
- 4. Hemangiomas
- 5. Polyarteritis nodosa

The atherosclerosis disease is a common disorder in general population characterized by the present of endothelial damage, secondary to the deposition in plaques of fatty material on their inner walls, silently and slowly blocking the lumen of the arteries, putting the blood flows at risk. This medical situation may finally develop ischemic and embolic event [1,2].

This pathophysiologic disorder may be affected or exacerbated by other comorbidities in some patients such as exogenous and endogenous factors. The atherosclerosis disease is commonly found in vessels of great or middle caliber, most of them illustrated to have a rich laminar blood flow, which allow the development of atherosclerotic plaques [3,4].

In this medical case, the patient presented an important autoimmune background; including SLE, APS, a prothrombotic predisposition, calcium, lipids and inflammation factors deposits, that may lead a deleterious role in the genesis of atherosclerosis in minor vessels that are not expected to be affected. Finally, the blood flow compromised in these vessels can be reflected in lesions of important organs such as kidneys, brain, heart and splanchnic bed [5,6,7].

In conclusion, Intra-Hepatic Atherosclerosis Disease discovered at the emergency room in the clinical scenario of the acute abdominal pain, has to be considered by clinicians and emergency physicians as differential diagnosis.

#### References

- 1. Saiura A, Umekita N, Inoue S, Maeshiro T, Miyamoto S, et al. (2001) Benign biliary stricture associated with atherosclerosis. Hepatogastroenterology 48: 81-82.
- Kim HJ, Lee KT, Kim SH, Lee JK, Lim JH, et al. (2003) Differential diagnosis of intrahepatic bile duct dilatation without demonstrable mass on ultrasonography or CT: benign versus malignancy. J Gastroenterol Hepatol 18: 1287-92.
- Nanashima A, Sumida Y, Tamaru N, Nakanuma Y, Abo T, et al. (2006) Intraductal papillary neoplasm of the bile duct extending superficially from the intrahepatic to extrahepatic bile duct. J Gastroenterol 41: 495-499.
- 4. Anand A, Malur K, Kawale J, Nadkar MY (2016) Mesenteric vasculitis in a case of systemic lupus erythematosus. Journal of The Association of Physicians of India 64: 70-73.
- 5. Ansari A, Larson PH, Bates HD (1986) Vascular manifestations of systemic lupus erythematosus. Angiology 37: 423-432.
- Conti F, Spinelli FR, Alessandri C, Pacelli M, Ceccarelli F, et al. (2014) Subclinical atherosclerosis in systemic lupus erythematosus and antiphospholipid syndrome: focus on β2GPI-specific T cell response. Arterioscler Thromb Vasc Biol 34: 661-668.
- Hügli RW, Gremmelmaier D, Jeanneret C, Koella C, Jehle AW, et al. (2011) Unusual vascular focal high-grade arterial stenoses in a young woman with systemic lupus erythematosus and secondary antiphospholipid syndrome. Lupus 20: 311-314.