

International Journal of Clinical & Medical Imaging



Medical Image

Title: Sonographic Picture of Sjögren's Syndrome

Bacem AEO Khalele*

Diagnostics and Pathology, Ministry of Health, Cairo, Egypt

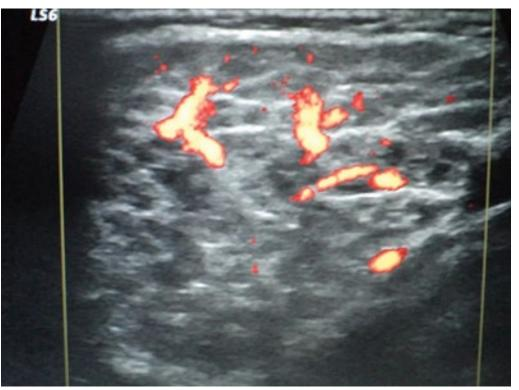

Figure 1: Sonographic picture characterizing a classic picture of Sjögren's syndrome.

This sonographic image characterizes a classic picture of Sjögren's syndrome (Figure 1) therein a heterogeneous echopattern of the glandular parenchyma is obvious along with atrophic diffue cystic cavities. The overall picturesque recaptitulates a characteristic "cribriform" appearance. Miliary sporadic calcifications are also conspicuous. Moreover, there appears a remarkable increase of vascularity on the Doppler interrogation.

*Corresponding author: Bacem AEO Khalele, Diagnostics and Pathology, Ministry of Health, Cairo, Egypt, E-mail: bacemottoman@gmail.com **Copyright:** © 2016 Khalele BAEO. This is an open-access article distributed under the terms of the Creative Commons Attribution License, which permits unrestricted use, distribution, and reproduction in any medium, provided the original author and source are credited.