ISSN: 2376-0249

Vol 4 • Iss 8• 1000575 Aug, 2017

DOI: 10.4172/2376-0249.1000575

Clinical Image

Webino Syndrome (Wall-Eyed Bilateral Internuclear Ophthalmoplegia)

Juneja H* and Surekha D

Department of Neurology, PGIMS, Rohtak, Haryana, India

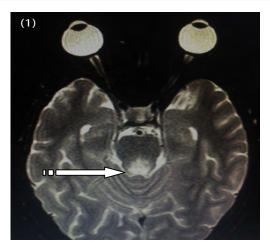

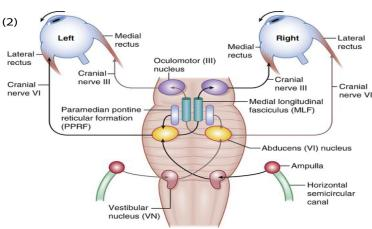

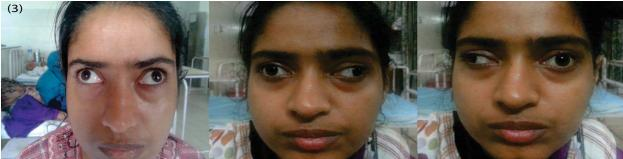

(Before treatment)



(After treatment)

- Figure 1: T2W MRI image showing bilateral lesions in dorsum of rostral pons.
- Figure 2: Showing horizontal eye movement pathway.
- Figure 3: Showing bilateral horizontal gaze internuclear ophthalmoplegia (wall eyed bilateral internuclear ophthalmoplegia/WEBINO).
- Figure 4: Showing improvement in bilateral horizontal gaze movement after one month of treatment with interferon beta.

*Corresponding author: Himanshu Juneja, Pt. B D Sharma PGIMS Rohtak 124001, Haryana, India, Tel: +91 9728208283; E-mail: himanshu_talkin@planetmail.net

Citation: Juneja H, Surekha D (2017) Webino Syndrome (Wall-Eyed Bilateral Internuclear Ophthalmoplegia). Int J Clin Med Imaging 4: 575. doi:10.4172/2376-0249.1000575

Copyright: © 2017 Juneja H, et al. This is an open-access article distributed under the terms of the Creative Commons Attribution License, which permits unrestricted use, distribution, and reproduction in any medium, provided the original author and source are credited.

Clinical Image

Multiple Sclerosis is an autoimmune disease of the Central Nervous System characterized by chronic inflammation, demyelination, gliosis and neuronal loss. The disease course can be relapsing-remitting or progressive type. Symptoms of Multiple Sclerosis are extremely varied and depend on location and severity of lesion within CNS. This is a case of nineteen years old female with multiple sclerosis presented in neurology clinic with chief complaints of diplopia on horizontal gaze and urinary retention. On examination patient was found to have bilateral conjugate horizontal gaze palsy with inability to converge her eyes. MRI brain revealed lesions in dorsum of pons extending into midbrain. Treatment given with injection methylprednisolone for 5 days followed by disease modifying therapy with interferon beta. After 4 weeks of therapy, patient has improved symptomatically. This presentation of multiple sclerosis as wall eyed bilateral internuclear ophthalmoplegia is rare and diagnostic of Multiple Sclerosis until proven otherwise (Figures 1-4).